Adult acquired flat foot

Mr Rajiv Limaye MS,FRCS, FRCS Orth Consultant Orthopaedic Surgeon

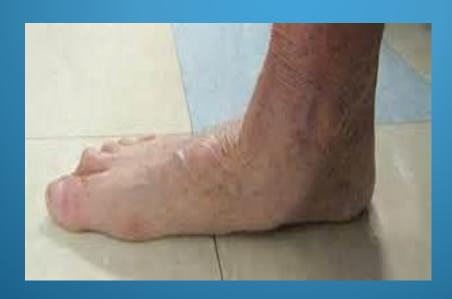

Introduction

- Common condition which can get missed
- Initial reports of treatment published in 1953
- Since then no major advances were seen until 1979
- Since the advent of imaging, better understanding

Anatomy

- Extensive origin and insertion
- Runs at a sharp angle behind medial malleolus
- Encased within a sheath
- Relative hypo-vascularity distal to medial malleolus
- Functions as plantar flexor of ankle and invertor of the foot
- Elevates the medial arch and locks the midfoot

Anatomy

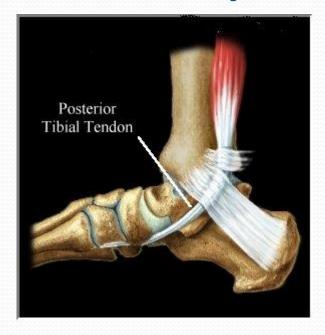

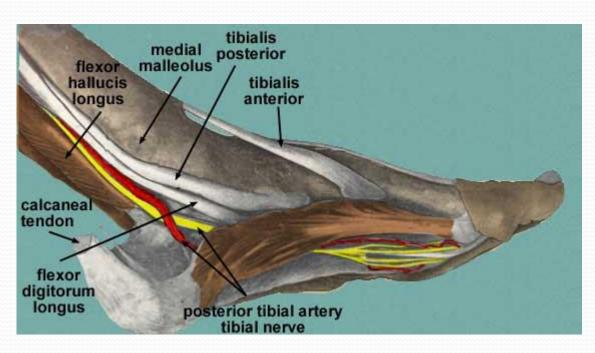

Pathology

- Poor area of vascularity leads to degenerartion
- Inflammation

 Poor excursion and hence thickening and stretching by 1 cm leads to severe malfunction

Aetiology

- Inflammatory causes
- Degenerative- over 55
- Traumatic- between 30-40
- Associated conditions- DM, HT, RA, patients on steroids, local injections etc..

History and Diagnosis

- Medial arch and ankle pain
- Swelling
- Loss of medial arch
- Pain on lateral side due to impingement
- Rapid shoe wear

Clinical findings

- Standing and sitting examination
- Flat foot
- Valgus position of the heel
- 'too many toes' sign
- Standing on tip toe sign- Johnson
- Strength of the tendon
- Stiffness of ankle, sub-talar joints
- Fixed deformities

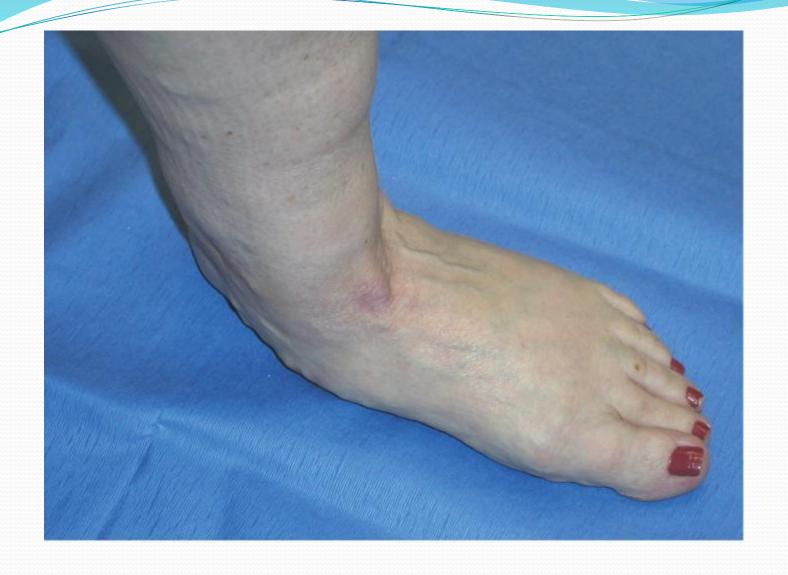

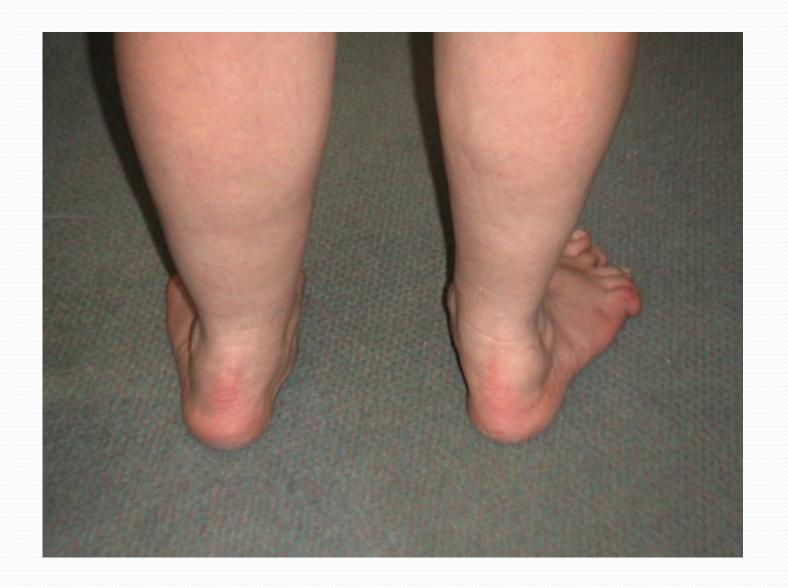

Tip toe sign

- Ask patient to stand on tip toes
- Watch the heel varus in normal foot..

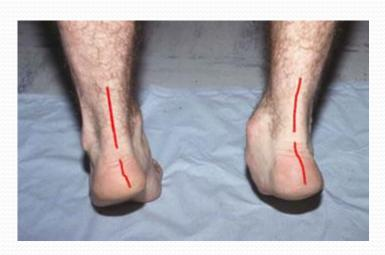

Imaging

- Plain standing x-rays- ankles with both feet
- Ultrasound- user dependent, cheap and quick
- MRI scan- very efficient in diagnosis and Conti developed a classification

Classification

- According to Johnson and Stromm
- Stage 1- tenosynovitis- normal length
- Stage 2- elongation, weak tendon and tearing leading to flatfoot however the deformity is flexible
- Stage 3- severe deformity, lateral pain and stiff hindfoot
- Stage 4- Pan talar and ankle fixed deformity

Treatment

- Depends on the stage
- Associated conditions to be addressed
- Always non- operative to start with..

Non- operative treatment

- Rest, NSAIDS, immobilisation
- Air cast boot
- Orthotics and medial arch supports

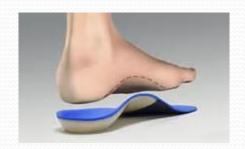

• Physiotherapy- deep soft tissue massage, cryotherapy

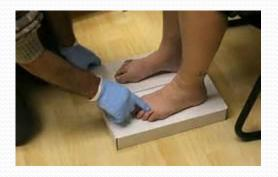

Surgical treatment

- Depends on the stage of the condition
- Stage 1- synovectomy, debridement of the tendon and repair
- Stage 2- calcaneal medial sliding osteotomy, FDL tendon transfer, lateral column lenghtening

Calcaneal osteotomy

- Lateral incision
- Medial slide
- Redirection of forces

TA pull becomes realigned in the direction of the hindfoot

Tendon transfers

- FDL- commonly used
- Split Tibialis anterior
- FHL

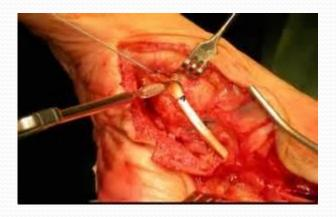

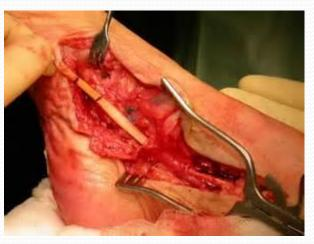

Lateral column lengthening

- In advanced deformity, lateral column is short
- Anterior calcaneal lenthening is done
- Distraction calcaneao-cuboid arthrodesis technique is advocated
 Lateral Column of the Foot

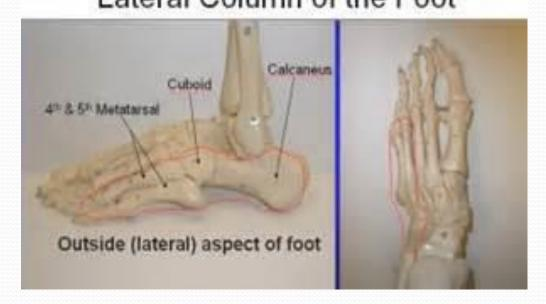

Stage 3/4

- Sub-talar fusion
- Triple arthrodesis
- Ankle and sub-talar fusion

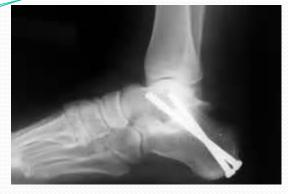

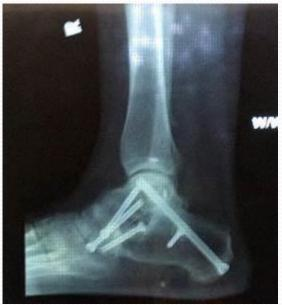

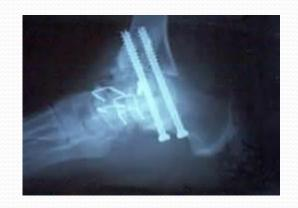

Outcome measures

- Generally the outcomes are better in early stages, particularly in stage 2
- The recovery time can be upto one year
- Any method of treatment usually has unto 80% success rates
- If left alone, arthritis is inevitable

Summary

- Common condition
- Easy diagnosis if you know the condition
- Early surgical intervention is much better than late surgery
- Post op gait analysis and functional outcome is much better

• Thank you for your attention...

Rajiv Limaye www. Nefaas.co.uk